## What is the best diagnosis?

- A. Sclerosing basal cell carcinoma
- B. Eccrine porocarcinoma
- C. Sebaceous carcinoma
- D. Pilomatrical carcinoma
- E. Merkel cell carcinoma

## Eccrine Porocarcinoma

Infiltrative Nests showing Squamous Differentiation



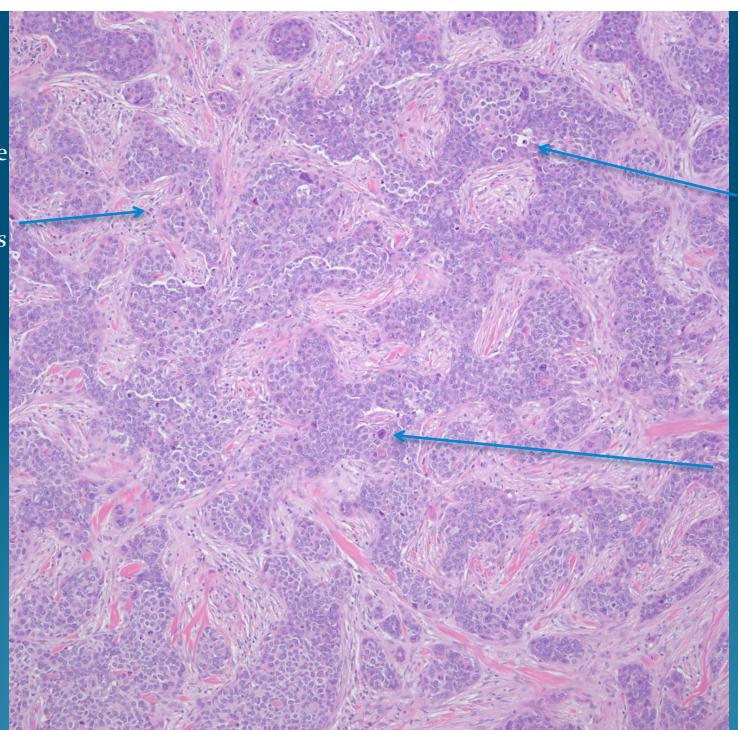

Ductal Differentiation

Cytologic Pleomor-Phism with Atypical MF